



CARDIORISK AAA SCREENING

Patient Name: ROY, JESSICA Date: 03-26-2025

DOB: 05/02/1985 Sex: F

Referring Provider: AMY BASS

Vascular Technician: TIFANY DOUGLAS

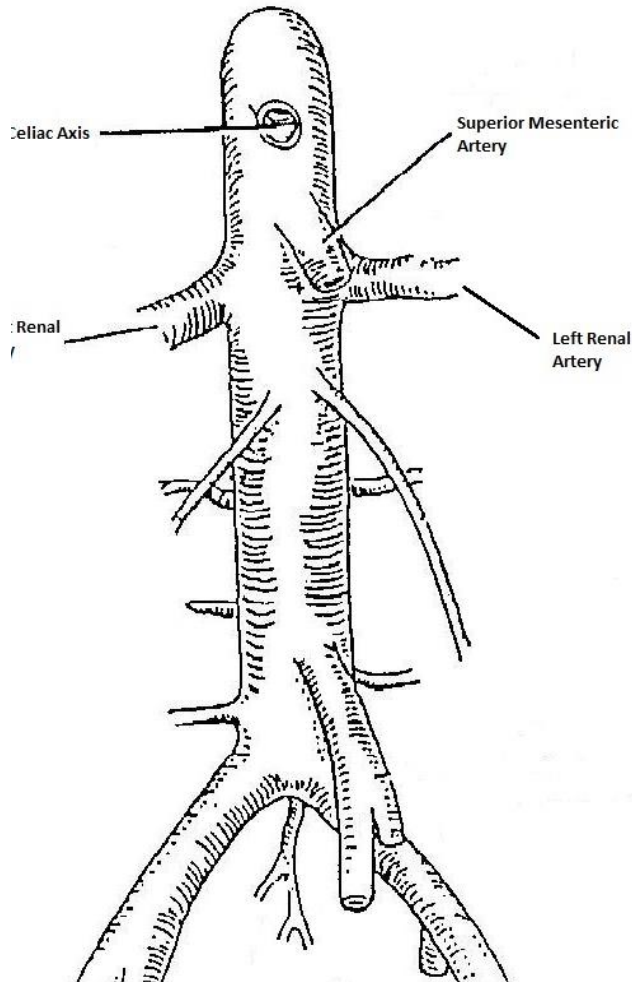

Aorta Prox

1.3 cm Trans X 1.3 cm AP

Aorta Mid

1.2 cm Trans X 1.2 cm AP

Aorta Distal

1.2 cm Trans X 1.2 cm AP

Comments: No Abdominal Aortic Dilatation / Aneurysm was identified in the submitted images. No plaque was identified in the submitted images.



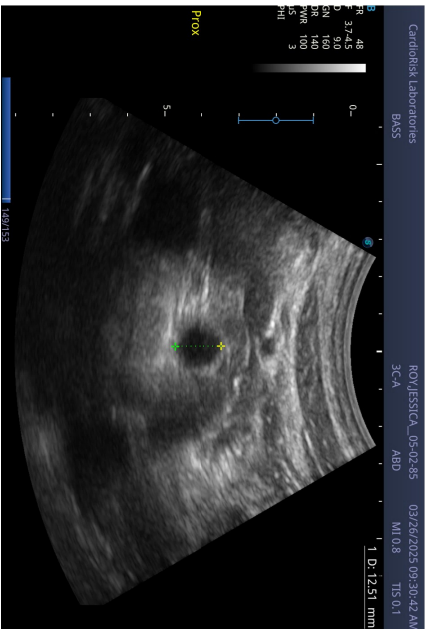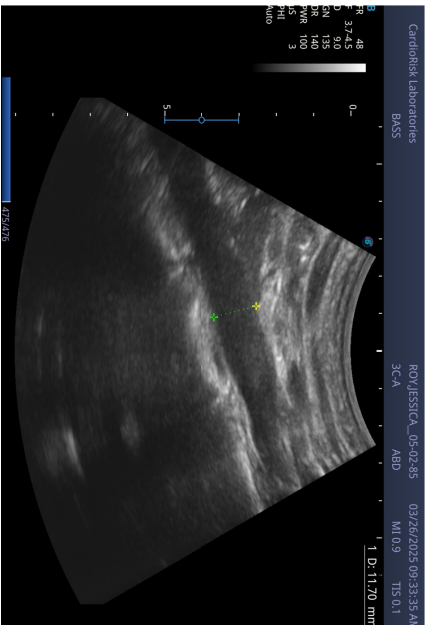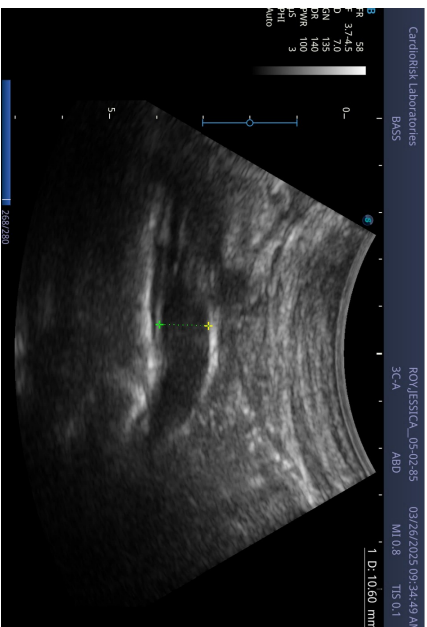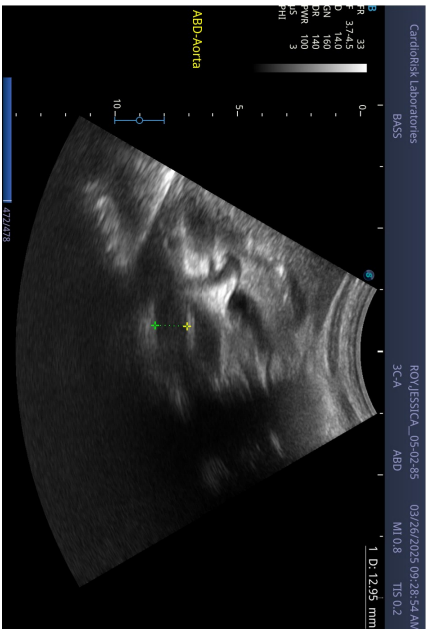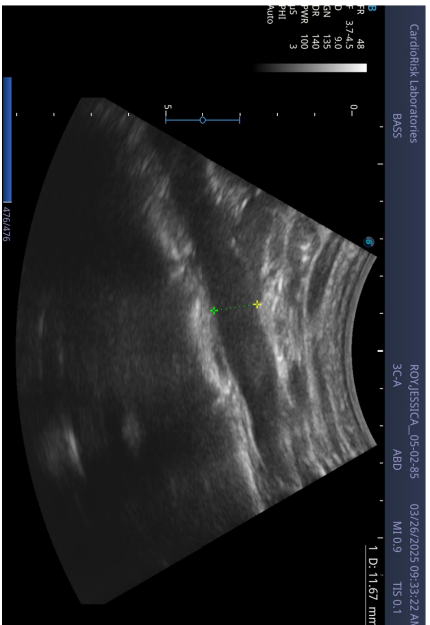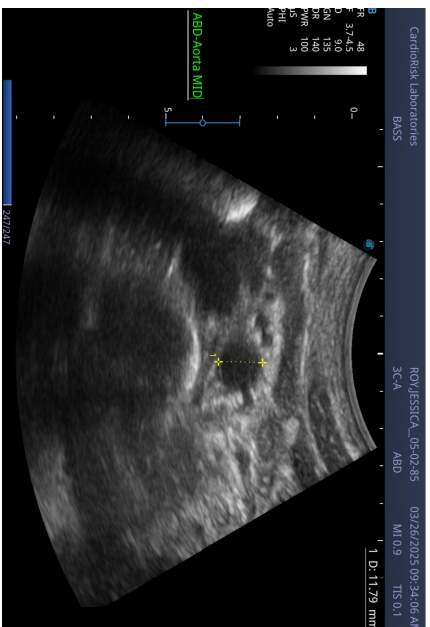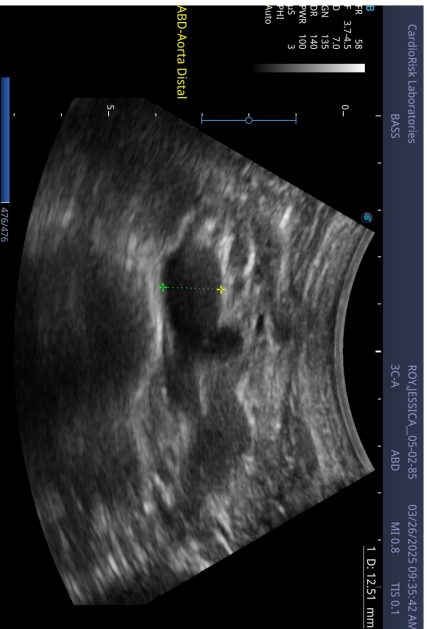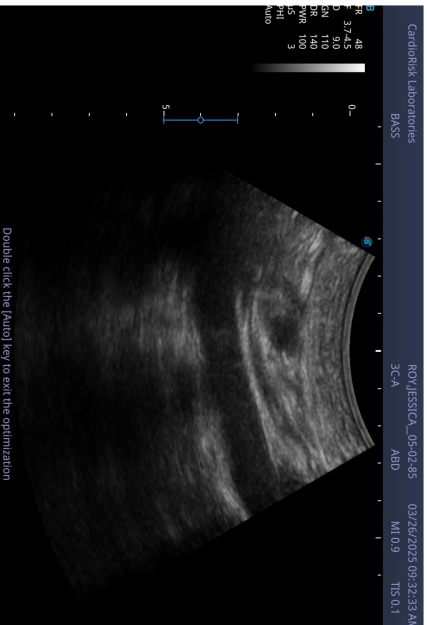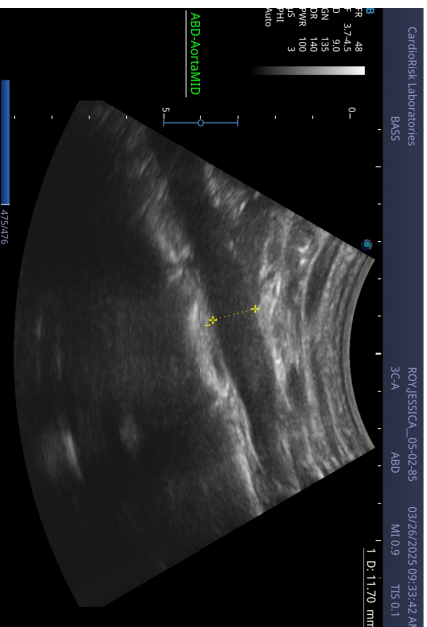

Double click the (Audio) key to exit the optimization